#### Fibrocartilaginous Embolic Myelopathy (FCEM) in animals

#### Dr. Sagiv Ben-Yakir

B.Sc. (in Biology, Tel Aviv University, Tel Aviv, Israel)

Doctor of Veterinary Medicine (D.V.M *in honor* from Ontario Veterinary College, University of Guelph, Guelph, Ontario, Canada)

Member of The Royal College of Veterinary Surgeons (M.R.C.V.S)

Certified Veterinary Acupuncturist (CVA by IVAS, San Diego, California, USA)

The Academic College at Wingate Institute, Israel

benyakir@netvision.net.il



- FCEM is an occlusion of a few branches of spinal cord blood vessels by fragments of fibrocartilage, believed to arise from an intervertebral disk material. The occlusion results in an ischemia & infarction of the spinal cord.
- FCEM occurs most frequently in dogs, but also in cats, horses, pigs, sheep & humans.
- FCEM affect any spinal cord segments, but it occurs most frequently in the animal general population at the cd. lumbar area. In cats & sm' dog breeds it occurs more frequently in the cervical spinal cord.
- FCEM occurs both in sm'& lg' breeds, more in Miniature Schnauzers, GSD, Labradors, Golden Retrievers & Irish Wolfhounds young to middle age both female:male 1:1. It occurs more in nonchondrodystrophic breeds, regardless the fact that chondrodystrophic breeds are more affected by Hansen type 1 disk disease.
- FCEM has a brief progressive course (a few hrs.) & then it becomes a non-progressive condition.
- Although emboli to the CNS can develop from variety of sources such as endocarditis, sepsis and fat but the most common form that is causing spinal cord infarction is fibrocartilaginous material that histochemically stains in a manner similar to intervertebral disk's nucleus pulposus. FC material found in arterioles & veins of the meninges & spinal cord results in an ischemic necrotizing myelopathy. Exactly how this material is distributed into the circulation of the spinal cord in not known, but several theories have been proposed. Most of these are based on the belief that FCE originate from the intervertebral disks. The most probable mechanism is herniation of the nucleus pulposus into the body of the vertebrae, followed by entrance into the internal vertabral venous plexus & then into the arteriovenous anastomosis. The material then enters the spinal cord in arteries, veins, or both



### Clinical signs(C.S)

The key clinical features of FCEM are an acute onset, a non-progressive course (except the first few hrs.), and a non painful dramatic asymmetric paresis/paralysis without involvement of the head. The c.s appear acutely & progress rapidly within 1-2 hrs. from an initial pain to an unilateral or in some cases a bilateral paralysis. A spinal hyperesthesia may be present at the onset of signs, but it absents after the c.s are stabilized. Trauma is not in the Hx, but dogs might be reported to be exercising at the time of the onset. Asymmetry is not found in every case but is a valuable sign when present

### Clinical signs(C.S)

The asymmetry is explained by the frequency of unilateral branches of the central branch of the vt. spinal artery. Lateralization of signs is very suggestive for FCEM because spinal cord compression generally cause bilateral signs (e.g., IVD herniation).

Absence of spinal cord hyperesthesia distinguishes FCEM from lesions w/compression such as Hansen type 1 IVDD, neoplasia, or vertebral fractures & disease processes in which there is inflammation such as meningomyelitis



#### **Diagnosis**

Based on Hx, C.S & exclusion of other causes.

No definitive antemortem Dx procedure exists for FCAM.

Dx is supported by evidence that rules out the presence of spinal cord compression, fractures and alike.

In FCEM - survey radiography & myelography findings are within normal limits with some slight swelling of spinal cord at the very first hrs. CSF – might show some slight increase in protein in the 1st day or so. In MRI – focal, intramedullary, hyperintense lesions with varying degrees of contrast enhancement may be seen in a segment of the spinal cord overlying an IVD in which the nucleus pulposus has undergone degenerative changes resulting in a loss of signal intensity. Also, – thyroid and hypertension should be evaluated as it might predispose to CNS vascular occlusion & infarction

#### **Treatment**

Corticosteroids might reduce spinal cord edema & inflammation – however there is no a significant association w/cortico' administration and the outcome. The issue is a controversial one.

Rest and physical rehabilitation



#### **Prognosis**

Poor prognosis.

Functional recovery if happens requires months



#### A feline FCEM case

Hx: 9 yrs. old castrated DSH tabby&white cat was presented to our clinic with no ability to walk neither support its wt. for the last few hrs. (at least 6 hrs.)

Px: 5.8 kg. a very nervous cat with hemiparalysis of rt side. LMN of rt. thoracic leg, UMN of rt. pelvic leg with rt. Horner's syndrome (Horner's syndrome = miosis, ptosis, enophthalmos w/elevation of nictating membrane/3<sup>rd</sup> eyelid)



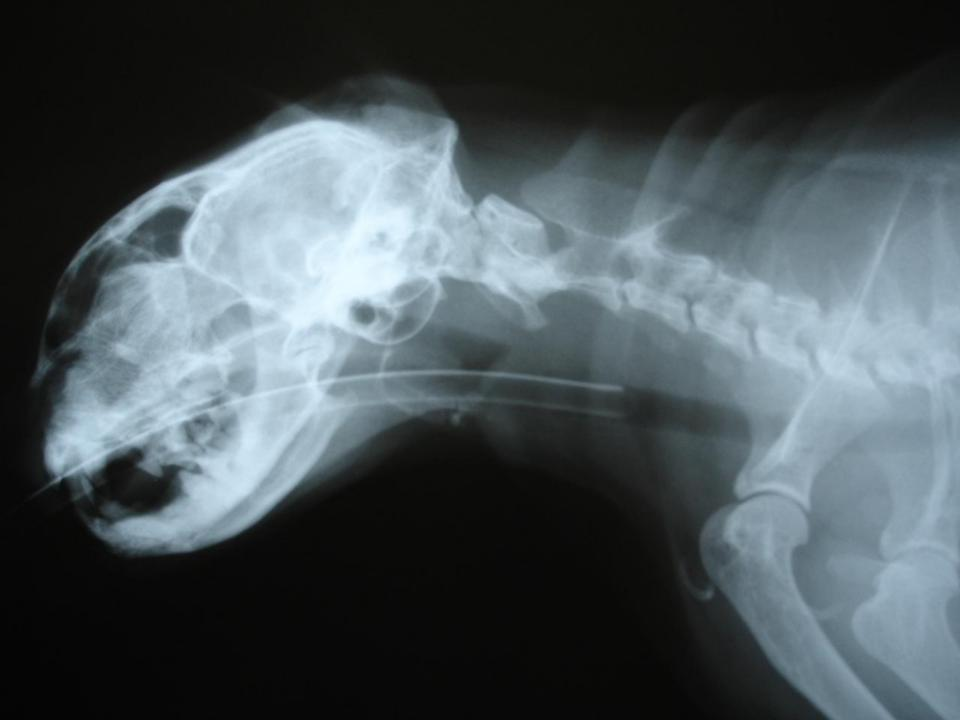

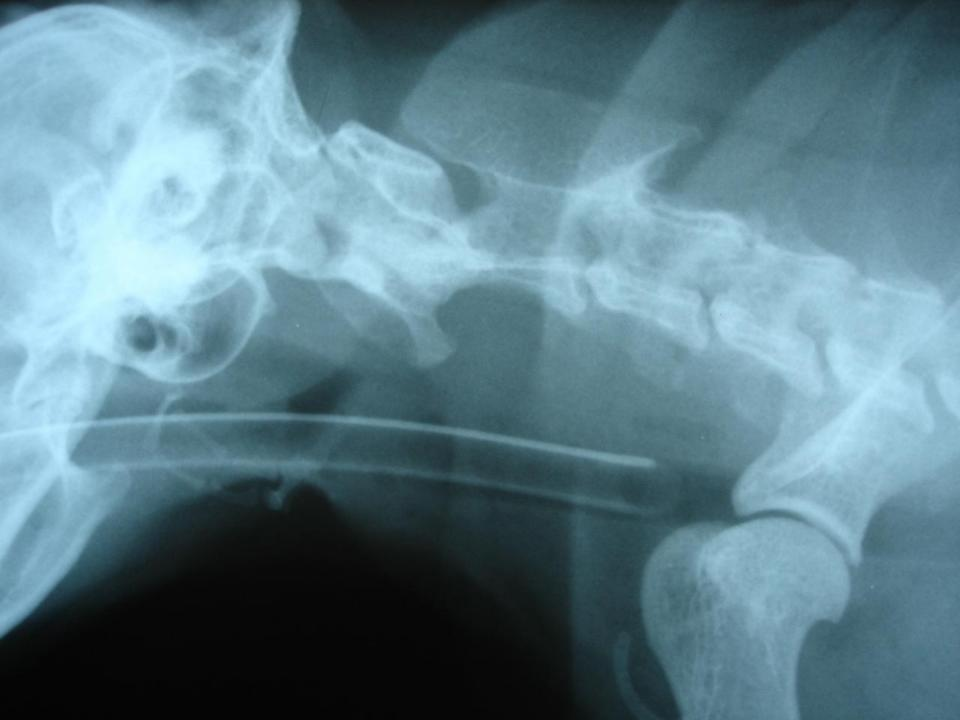

#### HOD-HASHARON VET CLI

Owner's name:		Animal name:		
	Time: 01-31-2013 00:32	Gender:		Age
WBC	8.1 x 10 <sup>9</sup> /L	5.5 - 19.5	MCV	
Lymph#	3.4 x 10°/L	0.8 - 7.0	MCH	
Mon#	0.4 x 10 <sup>9</sup> /L	0.0 - 1.9	MCHC	
Gran#	4.3 x 10°/L	2.1 - 15.0	RDW	
Lymph%	42.2 %	12.0 - 45.0	PLT	
Mon%	5.4 %	2.0 - 9.0	MPV	
Gran%	52.4 %	35.0 - 85.0	PDW	
RBC	$L = 2.96 \times 10^{12}/L$	4.60 - 10.00	PCT	
HGB \	L 40 g/L	93 - 153		
\HCT /	L 12.3 %	280-490	Eos%	

#### Bld smear -Hemobartonella T4 - normal



HASHAR	ON VET	CLINIC	
Animal	name:		
ender:		Age:	
5 - 19.5	MCV		
8 - 7.0	MCH		
1.9	MCHC		
- 15.0	RDW		
) - 45.0	PLT		
9.0	MPV		
) - 85.0	PDW		
10.00	PCT		
153	_		
- 49.0	Eos%		

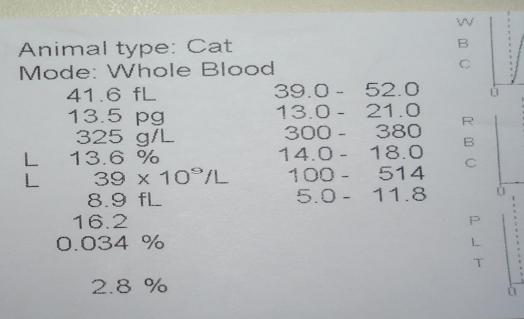

# We begun Rx with doxycycline i.v followed by p.o

SERIAL #: G/DL 1.2 2.5-4.4 ALB 22 20-150 U/L 105 10-118 U/L 753 200-1200 MG/DL 0.3 0.1-0.6 MG/DL 17 7-25 MG/DL CA++ 8.8 8.6-11.8 MG/DL PHOS 3.3 2.9-6.6 MG/DL 0.9 0.3-1.4 MG/DL 197 60-110 MOUL 143 138-160 4.6 3.7-5.8 MOUL 5.7 5.4-8.2 G/DL GLOB 4.5 2.3-5.2 G/DL HEM O, LIP O, ICT O

And acupuncture -

Due to the total picture of c.s the lesion was determined to be between C-07 to T-02, = extended **BL-11** 

Chinese needles inserted locally till hit the bone (25 mm w/dia 0.22 mm) at the area of BL-11

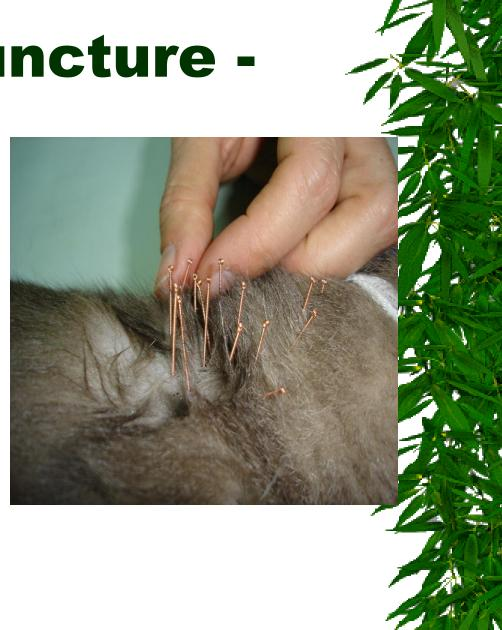

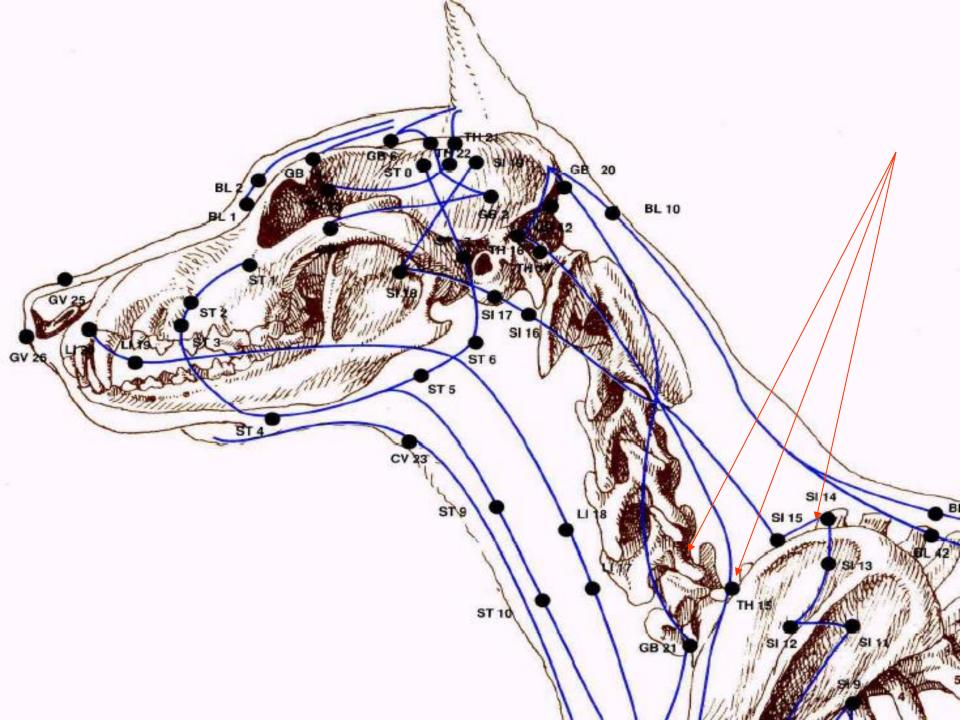

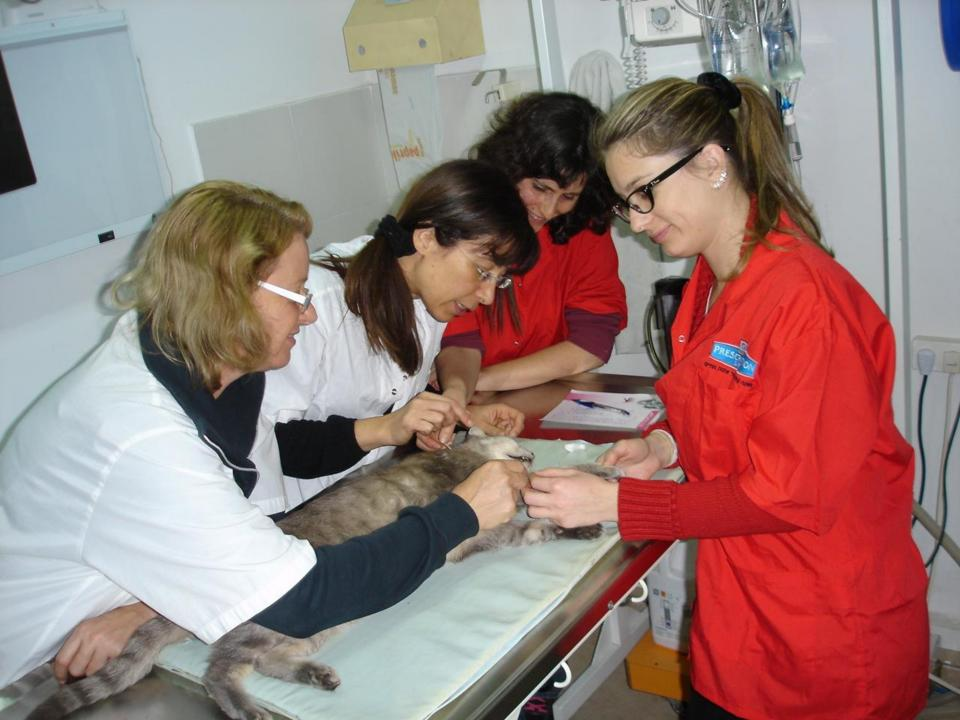

## Followed by injection of -

"GUNA NECK" –
A Sterile
Homeopathic
Remedy diluted in
0.9 % Saline to
treat neck maladies



#### **Another pt for Rx**

Owner is doing tid extension & flexion of all jts at rt fore&hind leg



## 4 days later





Since LMN – modification of Rx – performing acupuncture at pts. of rt. foreleg



## Followed by injection of -

"GUNA HANDFOOT"

A Sterile
Homeopathic
Remedy diluted in
0.9 % Saline built to
Rx hand/foot
maladies

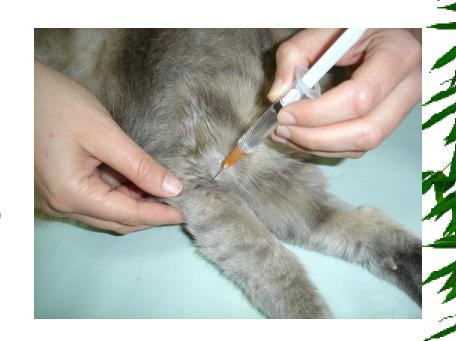

#### And a few days more -





#### More -

- Complete control on urine & feces
- No Hemobartonella parasites in bld smear
- No more Horner's syndrome

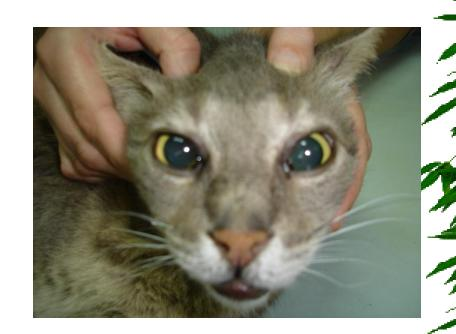





#### Over the last 6 yrs. -

We had five different cases of FCEM – we applied the same protocol with the same clinical result – return to a complete function

